

# Magnetic Resonance Imaging Correlates of Depression After Ischemic Stroke

Risto Vataja, MD; Tarja Pohjasvaara, MD, PhD; Antero Leppävuori, MD, PhD; Riitta Mäntylä, MD; Hannu Juhani Aronen, MD, PhD; Oili Salonen, MD, PhD; Markku Kaste, MD, PhD; Timo Erkinjuntti, MD, PhD

**Background:** Depression affects up to 40% of patients with ischemic stroke. The relationship between site and size of brain infarcts and poststroke depression is still not well characterized. Further possible contribution and interaction of white matter lesions and brain atrophy has not been studied previously. We conducted a magnetic resonance image–based study of the radiologic correlates of depression in a large, well-defined series of patients with ischemic stroke.

**Methods:** Modified *DSM-III-R* and *DSM-IV* criteria were used to diagnose depressive disorders during a comprehensive psychiatric evaluation in 275 of 486 consecutive patients aged 55 to 85 years 3 to 4 months after ischemic stroke. A standardized magnetic resonance imaging protocol detailed side, site, type, and extent of brain infarcts and extent of white matter lesions and brain atrophy.

**Results:** Depressive disorders were diagnosed in 109 patients (40%). Patients with depression had a higher

number and larger volume of infarcts affecting the prefrontosubcortical circuits, especially the caudate, pallidum, and genu of internal capsule, with left-sided predominance. Extent of white matter lesions and atrophy did not differ in patients with and without depression. Independent correlates of poststroke depression in a logistic regression model were mean frequency of infarcts in the genu of internal capsule on the left side (odds ratio [OR], 3.2; 95% confidence interval [CI], 1.0-10.1), mean frequency of infarcts in the pallidum of any side (OR, 1.6; 95% CI, 1.1-2.3), and mean volume of infarcts in the right occipital lobe (OR, 0.98; 95% CI, 0.96-0.99).

**Conclusion:** Lesions affecting the prefrontosubcortical circuits, especially on the left side, are correlates of depression after ischemic stroke.

*Arch Gen Psychiatry.* 2001;58:925-931

From the Department of Clinical Neurosciences, Memory Research Unit (Drs Vataja, Pohjasvaara, and Erkinjuntti), the Department of Psychiatry, Psychiatric Consultation Unit (Dr Leppävuori), the Department of Radiology (Drs Mäntylä, Aronen, and Salonen), and the Stroke Unit (Dr Kaste), Helsinki University Central Hospital, Helsinki, Finland; and the Department of Clinical Radiology, University of Kuopio, Kuopio, Finland (Dr Aronen).

**D**EPRESSION is a common neuropsychiatric consequence of stroke, affecting approximately 40% of the patients.<sup>1</sup> In addition to the psychosocial stress due to disability, loss of independence, and worsening of quality of life, neurobiological factors such as site of infarcts<sup>2</sup> and brain atrophy<sup>3</sup> have also been proposed to be related to depression after stroke. In their seminal works, Robinson<sup>4</sup> and Lipsey<sup>5</sup> and their colleagues reported that ischemic lesions located in the anterior parts of the brain were associated with more severe depression. Since then, inconsistent results on relations between infarct site and depression after stroke have been reported. Recent systematic reviews<sup>6,7</sup> of the many studies in this field have not supported the hypothesis of the significance of stroke lesion location and subsequent depression.

Silent infarcts,<sup>8</sup> white matter lesions (WMLs),<sup>9</sup> and risk factors of cerebrovas-

cular disease (CVD)<sup>10</sup> have also been associated with depression. The concept of “vascular depression” has been introduced for a syndrome of depression with onset late in life in patients with established vascular risk factors or CVD.<sup>11-13</sup> Previous studies on radiologic correlates of depression after stroke have had a limited focus on infarct features, neglecting the simultaneous effect of WMLs and atrophy. We hypothesized that brain infarcts and WMLs affecting the structures constituting the prefrontosubcortical circuits<sup>14,15</sup> would contribute to the development of depression after stroke in a complex way, analogously to that of poststroke dementia.<sup>16</sup> The present study is the first, to our knowledge, to systematically use the magnetic resonance imaging (MRI) technique and vigorous psychiatric methods in a large cohort of patients with ischemic stroke 3 to 4 months after stroke to investigate the radiologic correlates of depression after stroke.

## PATIENTS AND METHODS

### PATIENTS

The Helsinki Stroke Aging Memory Study was conducted at Helsinki University Central Hospital in Helsinki, Finland, between December 1, 1993, and March 1, 1995. The detailed clinical,<sup>17</sup> psychiatric,<sup>18</sup> and radiologic<sup>19,20</sup> procedures have been published previously. Patients with suspected stroke, defined as sudden or rapidly evolving transient or permanent symptoms or signs indicating a global or focal neurological dysfunction of suspected vascular origin,<sup>21</sup> were identified by daily survey of admissions to the emergency department at Helsinki University Central Hospital. Included patients were aged 55 to 85 years at the onset of illness, resided in Helsinki, and spoke Finnish. A total of 486 patients were initially evaluated 3 months after having a stroke. Recruitment of the consecutive patients for the psychiatric study started 3 months after and ended 1 month before recruitment for other procedures. Patient flow and reasons for nonenrollment are shown in the **Figure**. Of the 275 patients included in the study, 233 were living at home, 12 were in nursing homes, and 30 were hospitalized. Patients excluded from the psychiatric evaluation were more often dependent in activities of daily living and had more severe physical handicaps, more cognitive disturbances (as measured by the Mini-Mental State Examination), and a more severe stroke (as measured by the Scandinavian Stroke Scale) (**Table 1**).

The study was approved by the ethics committee of the Department of Clinical Neurosciences, Helsinki University Central Hospital.

### PROCEDURES

The protocol included a detailed structured clinical interview with the patient and a knowledgeable informant and a structured clinical and neurological examination by board-certified neurologists (T.P. and R.V.). The cases were also reviewed by a senior neurologist (T.E.). Cognitive function was assessed using the Mini-Mental State Examination,<sup>22</sup> stroke severity using the Scandinavian Stroke Scale,<sup>23</sup> aphasia using the Acute Aphasia Screening Protocol,<sup>24</sup> and

impairment in activities of daily living using the Barthel Index.<sup>25</sup>

Magnetic resonance imaging was performed with a 1.0-T system 3 to 4 months after the stroke occurred. All images were reviewed by a single neuroradiologist (R.M.) blinded to the clinical data. Reliability of the visual rating was tested by review of 60 MRI scans independently by the same rater (R.M.), a board-certified neuroradiologist (O.S.), and a general radiologist (H.J.A.). For the reliability of rating WMLs, weighted  $\kappa$  values for intraobserver agreement were 0.72 to 0.95 and for interobserver reliability were 0.72 to 0.93. For the reliability of rating brain atrophy, intraobserver reliability was 0.75 to 0.82 and the corresponding interobserver reliability was 0.61 to 0.74.

The number, type, side, site, and size of focal lesions were recorded. Lesions equivalent to the signal characteristics of cerebrospinal fluid on T1-weighted images and measuring more than 3 mm in diameter, as well as wedge-shaped corticosubcortical lesions, were regarded as brain infarcts. We did not use computer-based volumetric analysis. For estimation of lesion volumes, we grouped the infarcts into 4 categories based on their largest diameter (3-9, 10-29, 30-59, and  $\geq 60$  mm), and the radii used for calculations were 3, 10, 20, and 30 mm, respectively. The volume of the lesion was then estimated using the formula for calculating the volume of a ball. The number and volumes of infarcts affecting different anatomic sites were evaluated on both sides and on the right and left sides separately. The sites included (1) brain lobes (corticosubcortical lesions in the frontal, temporal, parietal, and occipital lobes); (2) vascular territories (deep and superficial anterior cerebral arteries, middle cerebral artery, posterior cerebral artery, internal cerebral artery, and border-zone areas); and (3) specific locations, ie, the medulla, pons, cerebellum, optic radiation, thalamus, caudate, putamen, pallidum, genu of internal capsule, anterior and posterior capsules, anterior and posterior corona radiata, anterior and posterior centrum semiovale, genu, body and splenium of corpus callosum, angular gyrus, hypothalamus, hippocampus, and amygdala. Prefrontosubcortical circuits<sup>14</sup> include connections among the frontal cortex, caudate, pallidum, thalamus, and thalamocortical circuit. The thalamocortical circuit includes the genu of internal capsule, anterior capsule, anterior corona radiata, and anterior centrum semiovale.

## RESULTS

Any depressive disorder was diagnosed in 109 (40%) of the 275 patients. Major depression was present in 71 patients (26%) and minor depression was present in 38 (14%) (Table 2). Patients with depression after stroke more often had a history of previous depressive episodes, had more severe stroke (a lower score on the Scandinavian Stroke Scale), and were more impaired in activities of daily living (lower score on the Barthel Index, more often dependent in activities of daily living) (**Table 5**).

Of the 275 patients, 63 (23%) used antidepressive medications at 3-month follow-up. For 57 of these patients, the antidepressant was prescribed first after the index stroke, and 42 of these patients belonged to the depressed group of 109 patients.

We counted the frequency and volumes of all infarcts affecting different brain regions in the 2 patient groups (Tables 3 and 4, respectively). Patients had  $3.2 \pm 2.5$  brain infarcts, of which  $1.7 \pm 1.6$  were located on the right hemisphere and  $1.6 \pm 1.4$  on the left hemisphere. Twelve patients fulfilling the clinical criteria for ischemic stroke and thus included in our study had no lesions fulfilling the radiologic criteria (ie, diameter  $< 3$  mm) for brain infarct. There was no difference in the total number of infarcts, the number of infarcts in the right or left hemisphere, or the number of infarcts in different lobes of the brain in patients with and without depression after stroke. However, patients with depression after stroke more frequently had lesions affecting the prefrontosubcortical circuits or some of its substructures (the caudate, pallidum, genu of internal capsule, and anterior capsule), especially in the left hemisphere (Table 3). Five of 6 pa-

White matter lesions were rated on proton density-weighted images in 6 areas: around the frontal and posterior horns; along the bodies of lateral ventricles; and in subcortical, deep, and watershed areas.<sup>19,20</sup> Periventricular WMLs around the frontal and posterior horns were classified based on size and shape into small cap ( $\leq 5$  mm), large cap (6-10 mm), and extending cap ( $> 10$  mm) and WMLs along the bodies of lateral ventricles into thin lining ( $\leq 5$  mm), smooth halo (6-10 mm), and irregular halo ( $> 10$  mm). White matter lesions in the subcortical, deep, and watershed areas were classified based on size (greatest diameter) and shape into small focal ( $\leq 5$  mm), large focal (6-10 mm), focal confluent (11-25 mm), diffusely confluent ( $> 25$  mm), and extensive (diffuse hyperintensity without distinct focal lesions affecting most of the white matter area). The number of each type of hyperintensity was counted, and extensive WMLs were rated as absent or present. Moderate and severe degrees of WMLs included large and extending caps at the periventricular area; smooth halo and irregular halo along the bodies of lateral ventricles; and focal confluent, diffusely confluent, and extensive WMLs in the subcortical, deep, and watershed areas. In addition, the extent of WMLs was graded using the 4-point scale of Fazekas et al.<sup>26</sup>

Brain atrophy was first rated as none, mild, moderate, or severe by comparison to standard images according to the methods of Scheltens<sup>27</sup> and Erkinjuntti<sup>28</sup> and their coworkers. Cortical atrophy was rated in the frontal, parietal, and occipital lobes; central atrophy in the temporal, frontal, and occipital horns and bodies of the lateral ventricles; and mediotemporal lobe atrophy in the entorhinal cortex and hippocampus. Cortical atrophy and central atrophy were expressed as the mean of the rating in all the bilateral areas rated and were divided into 2 groups: none to mild vs moderate to severe.

The clinical psychiatric examination was carried out after the MRI examination, 12 to 20 weeks (mean  $\pm$  SD,  $15.5 \pm 1.7$  weeks) after the index stroke. The examination included the computer-assisted structured interview Schedules for Clinical Assessment in Neuropsychiatry.<sup>29</sup> The main content of the schedules is the 10th version of the Present State Examination,<sup>30</sup> whose earlier version (ninth version) has been widely used in research concerning the elderly and physically ill patients. Most patients ( $n = 220$ ) were examined by

a senior psychiatrist (A.L.). The senior psychiatrist also supervised the afterwards data entry concerning patients examined by a resident psychiatrist ( $n = 55$ ). Both were blinded to the radiologic data. The data from the interviews were entered directly into a computer. Finally, the program evaluated a prediagnosis profile for the *DSM-III-R*<sup>31</sup> and *ICD-10*<sup>32</sup> categories. Severity of depression was measured using the Montgomery-Åsberg Depression Rating Scale. For the final diagnoses of depressive disorders, all psychiatric data from the clinical psychiatric examination, interviews with the close informants of patients when possible, psychiatric rating scales, and the Schedules for Clinical Assessment in Neuropsychiatry protocol were combined.

We included all patients with any *DSM-IV*<sup>33</sup> depressive disorders 3 to 4 months after stroke (**Table 2**). Also, the 54 patients (20%) who had had depressive episodes before the index stroke and the 83 (30%) with previous stroke episodes were included.

### STATISTICAL ANALYSIS

In the statistical analysis we compared patients with and without depression after stroke. According to our hypothesis, we expected to find more damage in the anatomic structures constituting the prefrontosubcortical circuits in depressed patients. First, we created a sum variable model of these circuits (see the "Procedures" subsection) and compared the number and volume of infarcts affecting the circuits and their substructures between the 2 groups.

After testing this hypothesis we analyzed all other areas covered by the MRI protocol to find other possible independent radiologic correlates for the poststroke depression. The Fisher exact test (2-tailed) was applied for categorical data and the Mann-Whitney nonparametric test was applied for continuous data throughout. No adjustments were made for multiple comparisons in statistical approaches. The  $\alpha$  level of significance was  $P < .05$ . There were no missing data in any of the analyses described. The radiologic variables that significantly differentiated patients in the 2 groups (**Table 3** and **Table 4**) were set to an adding multiple logistic regression analysis to find the independent MRI correlates of depression after stroke. The statistics were analyzed using the BMDP<sup>34</sup> and SAS<sup>35</sup> computer programs. Data are given as mean  $\pm$  SD.

tients with infarcts affecting the amygdala had depression (0.6% vs 4.6%;  $P = .04$ , 2-tailed Fisher exact test). On the right side, patients with depression had significantly more lesions affecting the right pallidum and significantly fewer lesions affecting the right occipital lobe. (Data concerning the frequency and volume of brain infarcts and WMLs in patients with minor vs major depression and in patients with first ever vs recurrent depressive episodes, as well as data concerning the frequency and volume of brain infarcts at sites that did not differ significantly between depressed and nondepressed patients, are available from the author on request.)

The total volume of all brain infarcts was  $33.7 \pm 47.7$  cm<sup>3</sup>. In patients with vs without depression after stroke, total infarct volume ( $35.9 \pm 52.4$  vs  $27.6 \pm 39.2$  cm<sup>3</sup>;  $df = 273$ ;  $P = .64$ , Mann-Whitney test) and volumes of infarcts in the right ( $21.6 \pm 41.0$  vs  $13.2 \pm 30.3$  cm<sup>3</sup>;  $P = .40$ )

and left ( $14.2 \pm 31.3$  vs  $14.4 \pm 30.2$  cm<sup>3</sup>;  $P = .43$ ) hemispheres did not differ significantly. Depressed patients had significantly larger lesions affecting the deep middle cerebral artery territory; caudate; pallidum; genu and anterior part of internal capsule; posterior corona radiata; and the amygdala, with a left-sided predominance (**Table 4**). Larger lesions in the right occipital lobes, however, were found in patients without depression.

No differences between the depressed and nondepressed groups were found in the percentage of moderate to severe WMLs; in mean Fazekas WML score; or in the extent of central, cortical, or mediotemporal lobe atrophy (**Table 6**).

We also compared the lesion site and size in patients with major ( $n = 71$ ) and minor ( $n = 38$ ) depression. Patients with major depression had more infarcts affecting the prefrontosubcortical circuit area on any side



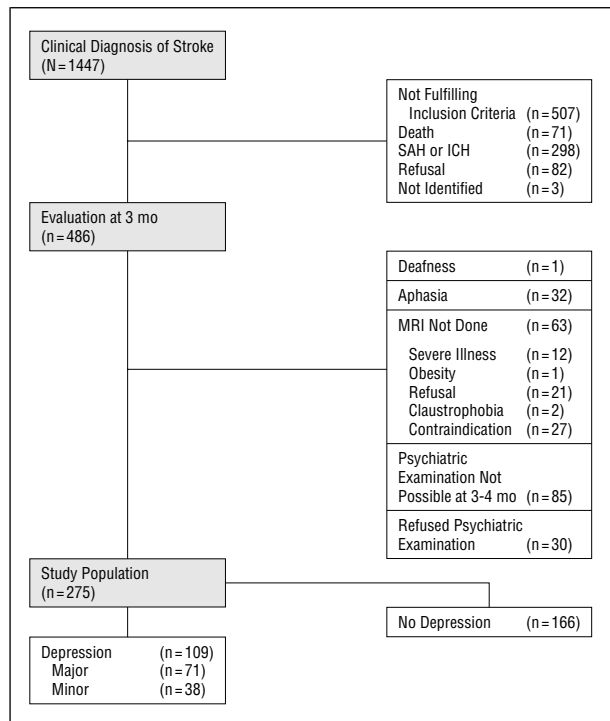

Patient flow in the Helsinki Stroke Aging Memory Study. SAH indicates subarachnoid hemorrhage; ICH, intracerebral hemorrhage; and MRI, magnetic resonance imaging.

**Table 1. Characteristics of Patients Excluded From and Included in the Study\***

Characteristic	Excluded Patients (n = 211)	Included Patients (n = 275)	P Value†
Age, mean ± SD, y	71.8 ± 7.9	70.7 ± 7.4	.07
Male	106 (50)	141 (51)	.44
Low education‡	75 (36)	83 (30)	.24
Living alone	118 (56)	149 (54)	.72
Previous stroke(s)	69 (33)	83 (30)	.55
MMSE score, mean ± SD	24.5 ± 5.4	25.8 ± 3.9	.01
AASP score, mean ± SD	47.0 ± 8.4	48.2 ± 4.6	.12
DSM-III-R dementia	41 (19)	49 (18)	.72
Dependent in daily life	110 (52)	95 (35)	<.001
SSS score, mean ± SD	50.2 ± 11.5	54.0 ± 8.7	<.001
Barthel score, mean ± SD	16.5 ± 5.2	18.4 ± 3.6	<.001

\*Data are given as number (percentage) except where otherwise indicated. MMSE indicates Mini-Mental State Examination; AASP, Acute Aphasia Screening Protocol; SSS, Scandinavian Stroke Scale (for stroke severity; higher score indicates less severe stroke; maximum score = 58); and Barthel, Barthel Index (for functional disability; higher score indicates less disability; maximum score = 20).

†The Fisher exact test (2-tailed) was applied for categorical data and the Mann-Whitney nonparametric test was applied for continuous data throughout.

‡Formal education of less than 6 years.

(1.8 ± 1.7 vs 1.2 ± 1.4;  $df=107$ ;  $P=.03$ , Mann-Whitney test) or on the right side ( $0.83 \pm 0.95$  vs  $0.45 \pm 0.86$ ;  $P=.02$ ). No significant differences in the size of the infarcts, the severity of WMLs, and the extent of brain atrophy were found between these patient groups (data not shown).

Of the 109 depressed patients, 77 had no depressive episodes before the index stroke and 32 had had 1 or more depressive episodes. The total number of brain

**Table 2. Depressive Disorders by DSM-IV Categories in 109 Patients With Depression in the Helsinki Stroke Aging Memory Study (N = 275)**

	Patients, No. (%)
<b>Major depression</b>	
Depressive disorder due to stroke	5 (1.8)
Vascular dementia with depressed mood	13 (4.7)
Major depressive disorder, single episode	42 (15.3)
Major depressive disorder, recurrent	11 (4.0)
<b>Subtotal</b>	<b>71 (25.8)</b>
<b>Minor depression</b>	
Dysthymic disorder	1 (0.4)
Adjustment disorder with depressed mood	22 (8.0)
Adjustment disorder with anxiety and depression	9 (3.3)
Major depressive disorder, in partial remission	4 (1.5)
Depressive disorder not otherwise specified	2 (0.7)
<b>Subtotal</b>	<b>38 (13.8)</b>

infarcts was significantly smaller in patients with first-ever depression after the index stroke compared with patients with previous episodes of depression ( $2.8 \pm 2.4$  vs  $4.1 \pm 2.6$ ;  $P=.01$ ,  $df=107$ , Mann-Whitney test), as was the number of right-sided infarcts ( $1.3 \pm 1.5$  vs  $2.3 \pm 1.8$ ;  $P=.005$ ). Furthermore, patients with first-ever depression had significantly fewer infarcts in the superficial medial cerebral artery area ( $0.9 \pm 1.1$  vs  $1.2 \pm 1.1$ ;  $P=.02$ ). There were no differences in the volumes of infarcts, severity of white matter changes, or extent of atrophy between these groups.

The independent MRI correlates of depression after stroke determined using logistic regression analysis were mean frequency of infarcts in the genu of internal capsule on the left side (odds ratio [OR], 3.2; 95% confidence interval [CI], 1.0-10.1), mean frequency of infarcts in the pallidum of any side (OR, 1.6; 95% CI, 1.1-2.3), and mean volume of infarcts in the right occipital lobe (OR, 0.98; 95% CI, 0.96-0.99).

#### COMMENT

To our knowledge, this is the first large MRI-based study that explores the radiologic correlates of depression after stroke. We systematically assessed the interaction among infarct side, site, number, and extent; WMLs; and atrophy. Depression after stroke is related to ischemic lesions affecting the prefrontosubcortical circuit, namely, the caudate, pallidum, and thalamocortical projection, including the genu of internal capsule and anterior capsule, especially in the left hemisphere. In a multivariate analysis, the independent correlates of depression after stroke were number of infarcts in the genu of internal capsule on the left side (OR, 3.2) and number of lesions in the pallidum of any side (OR, 1.6). Our results support the idea that lesions affecting the prefrontosubcortical circuits relate to a higher risk of depression after stroke.<sup>37,38</sup>

Evidence for the importance of pallidum in mood regulation is emerging from neuropathologic studies.<sup>39</sup> Furthermore, lesions in the pallidum have been related to reduced glutamatergic input to the dorsolateral prefrontal cortex and to depression.<sup>40</sup> The distinct prefrontosubcortical circuits, ie, orbitofrontal, dorsolateral, and anterior

**Table 3. Frequency of Brain Infarcts in Patients With and Without Depression After Stroke in the Helsinki Stroke Aging Memory Study**

Site	Mean (SD) No. of Brain Infarcts		P Value*
	Depression Absent (n = 166)	Depression Present (n = 109)	
Occipital lobe (right side)	0.18 (0.41)	0.09 (0.32)	.04
Caudate (any side)	0.31 (0.60)	0.48 (0.69)	.02
Caudate (left side)	0.15 (0.41)	0.27 (0.49)	.01
Pallidum (any side)	0.32 (0.61)	0.54 (0.73)	.005
Pallidum (right side)	0.17 (0.39)	0.27 (0.45)	.03
Pallidum (left side)	0.15 (0.36)	0.27 (0.44)	.02
Genu of internal capsule (left side)	0.03 (0.17)	0.11 (0.31)	.007
Anterior capsule (left side)	0.06 (0.24)	0.16 (0.36)	.009
Posterior corona radiata (any side)	0.32 (0.50)	0.49 (0.63)	.03
Posterior corona radiata (left side)	0.15 (0.35)	0.26 (0.46)	.03
Amygdala (any side)	0.006 (0.08)	0.05 (0.21)	.03
Prefrontosubcortical circuit (any side)	1.16 (1.39)	1.56 (1.61)	.02
Prefrontosubcortical circuit (left side)	0.57 (0.85)	0.86 (1.0)	.01

\*Mann-Whitney nonparametric test.

cingulate circuits,<sup>14</sup> run closely adjacent to each other in the genu of internal capsule<sup>38</sup> and are likely to be damaged together in case of an infarct in that area. In their seminal publication, Tatemichi et al<sup>41</sup> showed that an infarct affecting the genu of internal capsule was related to dementia and “frontal lobe symptoms.” We hypothesize that anatomic closeness of the 3 frontosubcortical circuits at the capsular genu and the thalamocortical connection relate lesions in this area to depression after stroke.

The amygdala has multiple connections to the frontosubcortical circuit, namely, the prefrontal cortex, striatum, and thalamus. Infarcts affecting the amygdala are rare (2% of patients in the present series). The overrepresentation of depression in patients with infarcts affecting the amygdala is an interesting finding that awaits confirmation in future MRI studies.

Depression after stroke was statistically significantly less common in patients with a higher frequency and larger volume of infarcts in the right occipital lobe. This eventual “protective effect” against depression is difficult to explain. Although right-sided lesions have been related to bipolar affective disorders<sup>42</sup> and mania,<sup>43</sup> this association has not been reported earlier. However, in a study by Sinyor et al,<sup>44</sup> 2 patients with large right-sided posterior infarcts had to be excluded from the analysis before the association between poststroke depression and proximity of the left-sided lesion location from the anterior pole of the brain could be demonstrated.

Patients with previous depressive episodes had more brain infarcts—reflecting more severe CVD—than patients with first-ever depression after stroke, consistent with the vascular depression hypothesis<sup>11-13</sup> of the relationship between chronic vascular disease and vulnerability to depression.

**Table 4. Brain Infarct Volumes in Patients With and Without Depression After Stroke in the Helsinki Stroke Aging Memory Study**

Site	Mean (SD) Brain Infarct Volume, cm <sup>3</sup>		P Value*
	Depression Absent (n = 166)	Depression Present (n = 109)	
Middle cerebral artery deep (any side)	6.4 (24.3)	13.5 (32.8)	.02
Middle cerebral artery (left side)	2.4 (15.1)	8.5 (26.4)	.02
Occipital lobe (right side)	11.9 (32.7)	2.2 (12.1)	.03
Caudate (any side)	6.7 (25.8)	12.3 (32.9)	.01
Caudate (left side)	2.8 (17.4)	7.4 (26.2)	.007
Pallidum (any side)	6.0 (24.4)	12.7 (32.8)	.001
Pallidum (right side)	3.9 (19.6)	4.8 (21.5)	.02
Pallidum (left side)	2.2 (15.1)	7.8 (26.3)	.009
Genu of internal capsule (left side)	0.7 (8.8)	7.0 (26.1)	.006
Anterior capsule (left side)	1.4 (12.4)	6.3 (24.2)	.007
Posterior corona radiata (any side)	11.9 (31.7)	19.8 (38.8)	.03
Posterior corona radiata (left side)	5.7 (23.1)	10.9 (30.1)	.03
Amygdala (any side)	.0007 (.009)	4.4 (25.1)	.03
Prefrontosubcortical circuit (any side)	46.1 (129.3)	78.8 (191.1)	.04
Prefrontosubcortical circuit (left side)	18.5 (83.7)	45.8 (15.6)	.02

\*Mann-Whitney nonparametric test.

In accordance with our core result, anterior lesions and lesions affecting the prefrontosubcortical circuit have been previously related to depression in many studies<sup>4,45-47</sup> but not in all.<sup>48-50</sup> Factors related to these inconsistent findings include selection of patients, distinction between major and minor depression, timing of evaluation, and, brain imaging techniques.<sup>2,7</sup> Differentiation between major and minor depression bears some difficulty after stroke,<sup>48</sup> and in the major analyses of the present series we did not make this distinction. However, in a subanalysis, infarcts affecting prefrontosubcortical circuits on any side or on the right side seemed to be more common in patients with major depression. Thus, minor and major depression might be pathoanatomically different entities, as suggested by some authors.<sup>51</sup> However, no specific location within these circuits (eg, the pallidum or caudate) was more common in individuals with major depression.

Left hemispheric lesion prominence in patients with depression after stroke has mostly been shown in studies 3 or more months after stroke, such as in our series. The anatomic correlates of depression after stroke might change over time: the left anterior lesion location might relate to a recent stroke, and this association might be weaker or nonexistent in longer follow-up.<sup>45,52</sup>

A critical issue in studies of pathoanatomic correlates of depression after stroke is the brain imaging techniques used. Compared with computed tomography (CT), MRI is superior in detecting the site, type, and extent of infarcts, especially in deep gray matter structures. In ad-

**Table 5. Characteristics of Patients With and Without Depression After Stroke in the Helsinki Stroke Aging Memory Study\***

Characteristic	Depression Absent (n = 166)	Depression Present (n = 109)	P Value†
Age, mean ± SD, y	70.9 ± 7.2	70.3 ± 7.7	.68
Male	89 (54)	52 (48)	.34
Low education‡	51 (31)	32 (29)	.56
Living alone	90 (54)	59 (54)	.64
Right handed	160 (96)	105 (96)	1.0
DSM-III-R dementia	31 (19)	18 (17)	.75
Previous stroke(s)	47 (28)	36 (33)	.42
Previous depression	22 (13)	32 (29)	.01
Dependent in ADLs§	48 (29)	47 (43)	.01
Diabetes mellitus	39 (23)	28 (26)	.39
Hypertension	83 (50)	43 (39)	.11
Atrial fibrillation	32 (19)	18 (16)	.63
Cardiac failure	32 (19)	21 (19)	1.0
Myocardial infarct	31 (19)	21 (19)	.63
SSS score, mean ± SD	55.2 ± 6.8	52.1 ± 10.6	<.001
Barthel score, mean ± SD	18.7 ± 3.4	17.8 ± 3.8	.002
AASP score, mean ± SD	48.5 ± 2.8	48.0 ± 5.5	.8
MADRS score, mean ± SD	3.3 ± 3.9	14.55 ± 7.6	<.001
MMSE score, mean ± SD	25.7 ± 4.3	25.8 ± 3.5	.53

\*Data are given as number (percentage) except where otherwise indicated. ADLs indicates activities of daily living; SSS, Scandinavian Stroke Scale (for stroke severity; higher score indicates less severe stroke; maximum score = 58); Barthel, Barthel Index (for functional disability; higher score indicates less disability; maximum score = 20); AASP, Acute Aphasia Screening Protocol; MADRS, Montgomery-Åsberg Depression Rating Scale; and MMSE, Mini-Mental State Examination.

†The Fisher exact test (2-tailed) was for categorical data and the Mann-Whitney nonparametric test was for continuous data throughout.

‡Formal education of less than 6 years.

§Patients required daily assistance, home attendant help, or admission to a nursing home.<sup>36</sup>

dition, small infarcts, WMLs, and mediotemporal lobe atrophy can also be more reliably estimated with MRI than with CT. Most previous CT-based studies used simple descriptions of lesion locations, eg, distance from frontal pole,<sup>4</sup> and only recently more detailed atlas-based lesion analyses have been applied.<sup>53</sup> Sensitivity to detect small deep lesions is likely a factor explaining some of the difference between previous studies and the present study. For example, in the present study, depressed patients did not have more infarcts in the basal ganglia area as a whole than non-depressed patients. However, when areas such as the caudate, putamen, and genu of internal capsule were studied, differences emerged, as described.

White matter lesions related to age, clinical CVD, and vascular risk factors have been associated with depression.<sup>54</sup> Suggested critical locations of WMLs related to depression include the left frontal deep white matter area.<sup>55</sup> We applied detailed reliable assessment of WMLs<sup>20</sup> but could not confirm a correlation between site or extent of WMLs and depression after stroke. This does not necessarily contradict previous studies<sup>55</sup> reporting a correlation with depression and WMLs, as these studies have included older patients with and without established CVD.

Atrophy relates to cumulative neuronal loss, and it has been suggested to be an independent correlate of late-life depression<sup>56</sup> and a risk factor for depression after stroke

**Table 6. Moderate to Severe White Matter Hyperintensity and Cerebral Atrophy in Patients With and Without Depression After Stroke\***

Region	Depression Absent (n = 166)	Depression Present (n = 109)	P Value†
Periventricular area	99 (60)	61 (56)	.36
Watershed areas	57 (34)	39 (36)	.55
Centrum semiovale	42 (25)	28 (26)	.63
Subcortical area	12 (7)	8 (7)	>.99
Fazekas white matter lesion score, mean ± SD	3.4 (1.5)	3.4 (1.6)	.97
Cortical atrophy	113 (68)	71 (65)	.69
Central atrophy	93 (56)	61 (56)	.64
Mediotemporal lobe atrophy	57 (34)	29 (27)	.11

\*Data are given as number (percentage) except where otherwise indicated.

†Fisher exact test (2-tailed).

in a study matching patients with and without depression for the size and location of their lesion and for age and sex.<sup>3</sup> In our study, with no such matching procedures, we did not find a correlation between extent of atrophy (evaluated by comparison to standard images) and depression after stroke.

Our study has several limitations. First, the patient sample is hospital based and might be biased in patient age, stroke type, and stroke severity. Second, we included patients with any number of infarcts on MRI to mimic a realistic clinical situation. This makes comparison with results of older CT-based studies that include patients with only one infarct difficult. Third, simple ratings of atrophy and WMLs, as well as volume estimates of infarcts, are less precise than using volumetric methods.

In conclusion, lesions affecting the frontosubcortical circuit, especially the caudate, pallidum, and genu of internal capsule, and in particular on the left side, are correlates of depression after stroke. This finding might be important in understanding the pathophysiology of depressive disorders. Furthermore, an infarct located in these critical locations should make the clinician alert in diagnosis and treatment of eventual depression after stroke, an independent correlate of stroke-related independence.

Accepted for publication April 19, 2001.

This study was supported in part by grants from the Medical Council of the Academy of Finland, Helsinki (Drs Mäntylä, Aronen, and Erkinjuntti); the Clinical Research Institute, Helsinki University Central Hospital (Drs Vataja, Pohjasvaara, and Mäntylä); The Finnish Alzheimer Foundation for Research, Helsinki (Drs Vataja, Pohjasvaara, and Erkinjuntti); and the University of Helsinki (Drs Erkinjuntti and Pohjasvaara).

We thank Vesa Kuusela, senior research officer, Statistics Finland, Helsinki, for statistical support and review.

Corresponding author and reprints: Timo Erkinjuntti, MD, PhD, Department of Clinical Neurosciences, Memory Research Unit, Helsinki University Central Hospital, PO Box 300, FIN-00029 HUS, Finland (e-mail: timo.erkinjuntti@hus.fi).

1. Robinson RG. Prevalence of depressive disorders. In: *The Clinical Neuropsychiatry of Stroke*. Cambridge, England: Cambridge University Press; 1998:53-59.
2. Robinson RG. Relation of depression to lesion location. In: *The Clinical Neuropsychiatry of Stroke*. Cambridge, England: Cambridge University Press; 1998:93-124.
3. Starkstein SE, Robinson RG, Price TR. Comparison of patients with and without poststroke major depression matched for size and location of lesion. *Arch Gen Psychiatry*. 1988;45:247-252.
4. Robinson RG, Kubos KL, Starr LB, Rao K, Price TR. Mood changes in stroke patients: relationship to lesion location. *Compr Psychiatry*. 1983;24:555-566.
5. Lipsey JR, Robinson RG, Pearson GD, Rao K, Price TR. Mood change following bilateral hemisphere brain injury. *Br J Psychiatry*. 1983;143:266-267.
6. Carson JA, MacHale S, Allen K, Lawrie SM, Dennis M, House A, Sharpe M. Depression after stroke and lesion location: a systematic review. *Lancet*. 2000;356:122-127.
7. Singh A, Herrmann N, Black SE. The importance of lesion location in poststroke depression: a critical review. *Can J Psychiatry*. 1998;43:921-927.
8. Fujikawa T, Yamawaki S, Touhouda Y. Incidence of silent cerebral infarction in patients with major depression. *Stroke*. 1993;24:1631-1634.
9. Iidaka T, Nakajima T, Kawamoto K, Fukuda H, Suzuki Y, Maehara T, Shiraishi H. Signal hyperintensities on brain magnetic resonance imaging in elderly depressed patients. *Eur Neurol*. 1996;36:293-299.
10. Steffens DC, Helms MJ, Krishnan KR, Burke GC. Cerebrovascular disease and depression symptoms in the Cardiovascular Health Study. *Stroke*. 1999;30:2159-2166.
11. Alexopoulos GS, Meyers BS, Young RC, Campbell S, Silbersweig D, Charlson M. "Vascular depression" hypothesis. *Arch Gen Psychiatry*. 1997;54:915-922.
12. Krishnan KR, Hays JC, Blazer DG. MRI-defined vascular depression. *Am J Psychiatry*. 1997;154:497-501.
13. Alexopoulos GS, Meyers BS, Young RC, Kakuma T, Silbersweig D, Charlson M. Clinically defined vascular depression. *Am J Psychiatry*. 1997;154:562-565.
14. Cummings J. Frontal-subcortical circuits and human behavior. *Arch Neurol*. 1993;50:873-880.
15. Alexander GE, Crutcher MD. Parallel organization of functionally segregated circuits linking basal ganglia and cortex. *Ann Rev Neurosci*. 1986;9:357-381.
16. Pohjasvaara T, Mäntylä R, Salonen O, Aronen HJ, Ylikoski R, Hietanen M, Kaste M, Erkinjuntti T. How complex interactions of ischemic brain infarcts, white matter lesions, and atrophy relate to poststroke dementia. *Arch Neurol*. 2000;57:1295-1300.
17. Pohjasvaara T, Erkinjuntti T, Vataja R, Kaste M. Dementia three months after stroke: baseline frequency and effect of different definitions of dementia in the Helsinki Stroke Aging Memory Study (SAM) cohort. *Stroke*. 1997;28:785-792.
18. Pohjasvaara T, Leppävuori A, Siira I, Vataja R, Kaste M, Erkinjuntti T. Frequency and clinical determinants of post-stroke depression. *Stroke*. 1998;29:2311-2317.
19. Mäntylä R, Erkinjuntti T, Salonen O, Aronen HJ, Peltonen T, Pohjasvaara T, Standerskjöld-Nordenstam C-G. Variable agreement between visual rating scales for white matter hyperintensities on MRI: comparison of 13 rating scales in a post-stroke cohort. *Stroke*. 1997;28:1614-1623.
20. Mäntylä R, Aronen HJ, Salonen O, Korpelainen M, Peltonen T, Standerskjöld-Nordenstam CG, Erkinjuntti T. The prevalence and distribution of white matter changes on different MRI pulse sequences in a post-stroke cohort. *Neuroradiology*. 1999;41:657-665.
21. Stroke—1989: recommendations on stroke prevention, diagnosis and therapy: report of the WHO Task Force on Stroke and Other Cerebrovascular Disorders. *Stroke*. 1989;20:1407-1431.
22. Folstein MF, Folstein SE, McHugh PR. "Mini-Mental State": a practical method for grading the cognitive state of patients for the clinician. *J Psychiatr Res*. 1975;12:189-198.
23. Scandinavian Stroke Study Group. Multicenter trial of hemodilution in ischemic stroke: background and study protocol. *Stroke*. 1985;16:885-890.
24. Crary MA, Haak NJ, Malinsky AE. Preliminary psychometric evaluation of an acute aphasia screening protocol. *Aphasiology*. 1989;3:611-618.
25. Mahoney FI, Barthel DW. Functional evaluation: the Barthel Index: a simple index of independence useful in scoring improvement in the rehabilitation of the chronically ill. *Rehabilitation*. 1965;4:61-65.
26. Fazekas F, Chawluk JB, Alavi A, Hurtig HI, Zimmerman RA. M signal abnormalities at 1.5 T in Alzheimer's dementia and normal aging. *AJR Am J Roentgenol*. 1987;149:351-356.
27. Scheltens P, Leys D, Barkhof F, Huglo D, Weinstein HC, Vermersch P, Kulper MA, Steinling M, Wolters E, Valk J. Atrophy of medial temporal lobes on MRI in "probable" Alzheimer's disease and normal aging: diagnostic value and neuropsychological correlates. *J Neurol Neurosurg Psychiatry*. 1992;55:967-972.
28. Erkinjuntti T, Lee DH, Gao F, Scheltens R, Eliasziw M, Fry R, Merskey H, Hachinski VC. Temporal lobe atrophy on MRI in the diagnosis of early Alzheimer's disease. *Arch Neurol*. 1993;50:305-310.
29. Wing JK, Babor T, Brugha T, Burke J, Cooper JE, Giel R, Jablenski A, Regier D, Sartorius N. SCAN: Schedules for Clinical Assessment in Neuropsychiatry. *Arch Gen Psychiatry*. 1990;47:589-593.
30. Wing JK, Cooper JE, Sartorius N. *Measurement and Classification of Psychiatric Symptoms: Instruction Manual for the PSE*. Cambridge, England: Cambridge University Press; 1974.
31. American Psychiatric Association. *Diagnostic and Statistical Manual of Mental Disorders, Revised Third Edition*. Washington, DC: American Psychiatric Association; 1987.
32. World Health Organization. *The ICD-10 Classification of Mental and Behavioral Disorders: Clinical Definitions and Diagnostic Guidelines*. Geneva, Switzerland: World Health Organization; 1989:25-31.
33. American Psychiatric Association. *Diagnostic and Statistical Manual of Mental Disorders, Fourth Edition*. Washington, DC: American Psychiatric Association; 1994.
34. *BMDP New System for Windows*. Los Angeles, Calif: BMDP; 1994.
35. *SAS Procedures Guide, Version 6*. 3rd ed. Cary, NC: SAS Institute Inc; 1990.
36. Tatemichi TK, Desmond DW, Stern Y, Paik M, Sano M, Bagiella E. Cognitive impairment after stroke: frequency, patterns and relationship to functional abilities. *J Neurol Neurosurg Psychiatry*. 1994;57:202-207.
37. Soares JC, Mann JJ. The anatomy of mood disorders: review of structural neuroimaging studies. *Biol Psychiatry*. 1997;41:86-106.
38. Burruss JW, Hurley RA, Taber KH, Rauch RA, Norton RE, Hayman LA. Functional neuroanatomy of the frontal lobe circuits. *Radiology*. 2000;214:227-230.
39. Baumann B, Danos P, Dieter K, Dickmann S, Leshinger A, Stauch R, Wurthmann G, Bernstein H-G. Reduced volume of limbic system-affiliated basal ganglia in mood disorders: preliminary data from a post-mortem study. *J Neuropsychiatry Clin Neurosci*. 1999;11:71-78.
40. Lauterbach EC. External globus pallidus in depression [letter]. *J Neuropsychiatry Clin Neurosci*. 1999;11:515-516.
41. Tatemichi TK, Desmond DW, Prohovnik I, Cross DT, Gropen TI, Mohr JP, Stern Y. Confusion and memory loss from capsular genu infarction: a thalamocortical disconnection syndrome? *Neurology*. 1992;42:1966-1979.
42. Berthier ML, Kulisevsky J, Gironell A, Beitez JA. Poststroke bipolar affective disorder: clinical subtypes, concurrent movement disorders, and anatomical correlates. *J Neuropsychiatry Clin Neurosci*. 1996;8:160-167.
43. Starkstein SE, Mayberg HS, Berthier ML, Fedoroff P, Price TR, Dannals RF, Wagner HN, Leiguarda R, Robinson RG. Mania after brain injury: neuroradiological and metabolic findings. *Ann Neurol*. 1990;27:652-659.
44. Sinyor D, Jacques P, Kaloupek DG, Becker R, Goldberg M, Coopersmith H. Post-stroke depression and lesion location: an attempted replication. *Brain*. 1986;109:537-546.
45. Åström M, Adolffson R, Asplund K. Major depression in stroke patients: a 3-year longitudinal study. *Stroke*. 1993;24:976-982.
46. Starkstein SE, Robinson RG, Berthier ML, Parikh RM, Price TR. Differential mood changes following basal ganglia vs thalamic lesions. *Arch Neurol*. 1988;45:725-730.
47. Herrmann M, Bartels C, Schumacher M, Wallesch C-W. Poststroke depression: is there a pathoanatomic correlate for depression in the postacute stage of stroke? *Stroke*. 1995;26:850-856.
48. Gainotti G, Azzoni A, Gasparini F, Marra C, Razzano C. Relation of lesion location to verbal and nonverbal mood measures in stroke patients. *Stroke*. 1997;28:2145-2149.
49. MacHale S, O'Rourke SJ, Wardlaw JM, Dennis MS. Depression and its relation to lesion location after stroke. *J Neurol Neurosurg Psychiatry*. 1998;64:371-374.
50. Sharpe M, Hawton K, House A, Molyneux A, Sandercock P, Bamford J, Warlow C. Mood disorders in long-term survivors of stroke: associations with brain lesion location and volume. *Psychol Med*. 1990;20:815-828.
51. Paradiso S, Robinson RG. Minor depression after stroke: an initial validation of the DSM-IV construct. *Am J Geriatr Psychiatry*. 1999;7:244-251.
52. Shimoda K, Robinson RG. The relationship between post-stroke depression and lesion location in long-term follow-up. *Biol Psychiatry*. 1999;45:287-292.
53. Singh A, Black SE, Herrmann N, Leibovitch SF, Ebert PL, Lawrence J, Szalai JP. Functional and neuroanatomical correlations in poststroke depression: the Sunnyside Stroke Study. *Stroke*. 2000;31:637-644.
54. Krishnan KR, Gadge KM. The pathophysiological basis for late life depression: imaging studies of the aging brain. *Am J Geriatr Psychiatry*. 1996;4(suppl 1):S22-S33.
55. Greenwald BS, Kramer-Ginsberg E, Krishnan KR, Ashtari M, Auerbach C, Patel M. Neuroanatomic localization of magnetic resonance imaging signal hyperintensities in geriatric depression. *Stroke*. 1998;29:613-617.
56. Kumar A, Bilker W, Jin Z, Udupa J. Atrophy and high intensity lesions: complementary neurobiological mechanisms in late-life major depression. *Neuropsychopharmacology*. 2000;22:264-274.